

Medical Adventures in Ecuador

A Short Course in Tropical Medicine

Jonathan J. Sorci, MD ScD

Medical Director

CHS Member Appeals

UnitedHealthcare

September 12, 2024





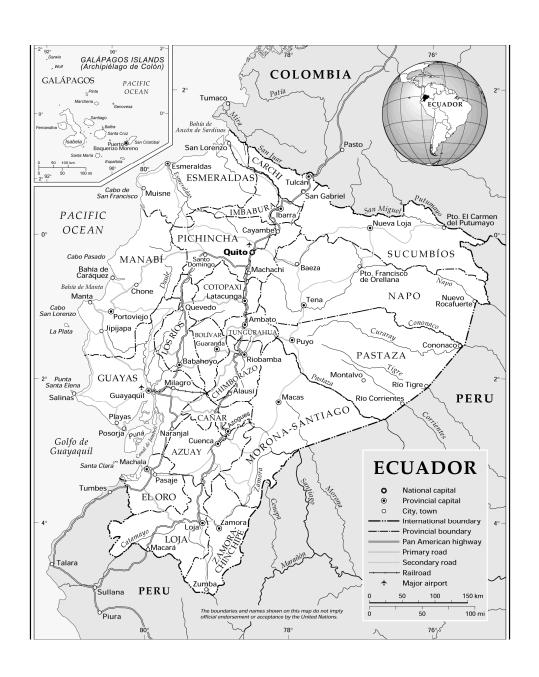







































HOSPITAL VOZANDES
CALLE VILLALENGUA 263
IÑAQUITO
TELEFONO 252 142

Quito, a

de

de 19

(nombre del paciente)

INDICACIONES

HOSPITAL VOZANDES ALLE VILLALENGUA 263 - IÑAQUITO





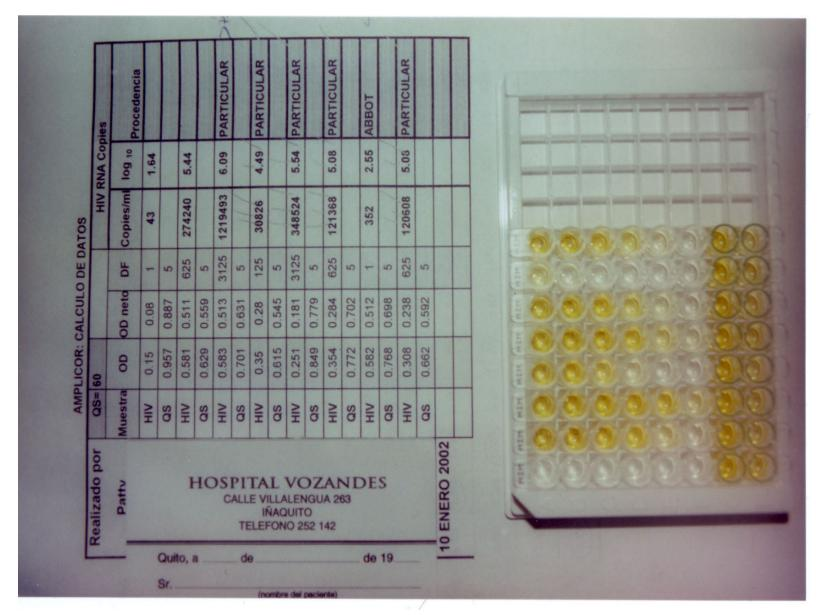



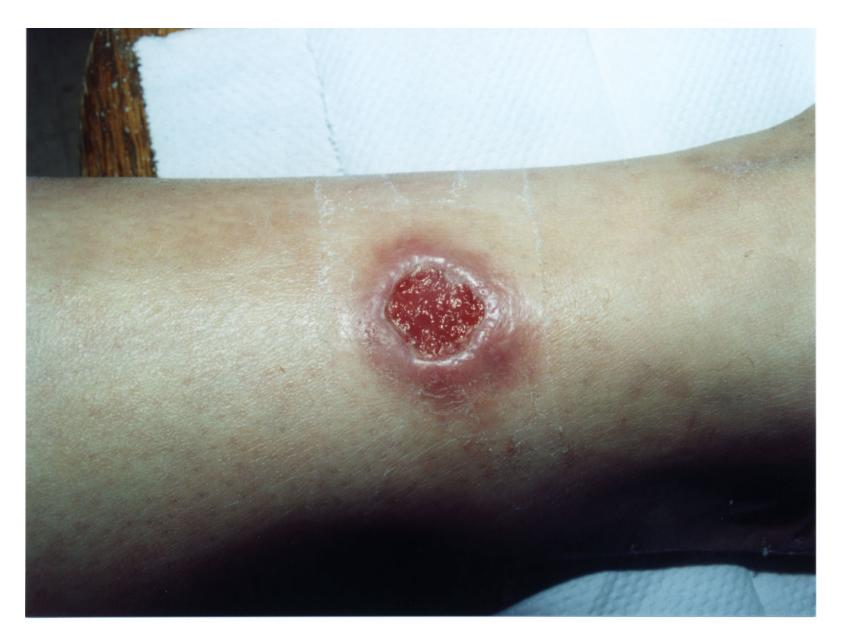



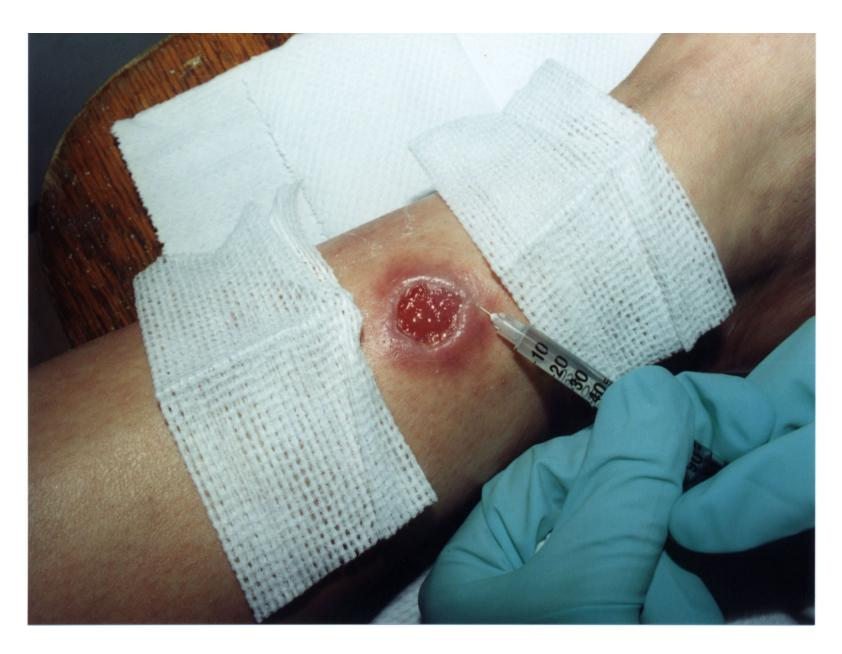



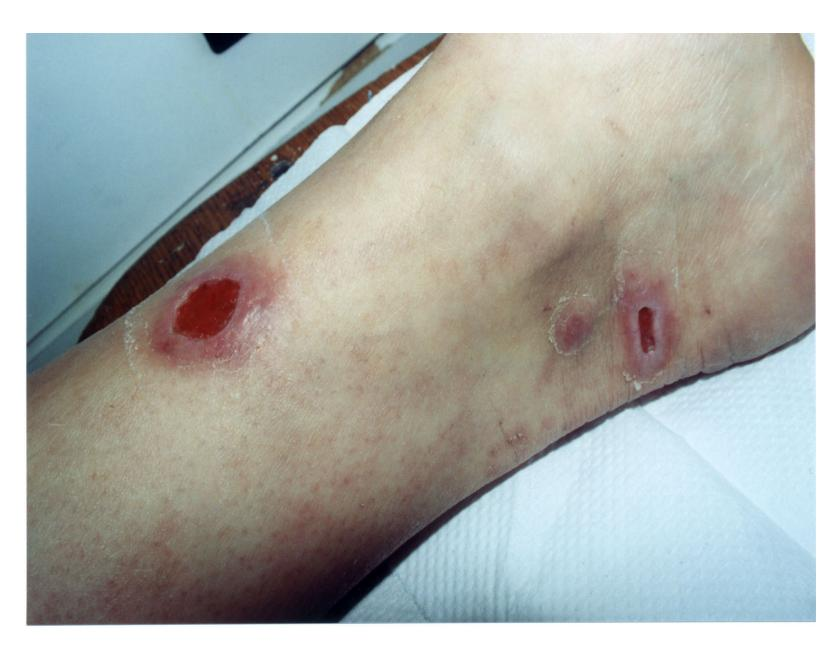



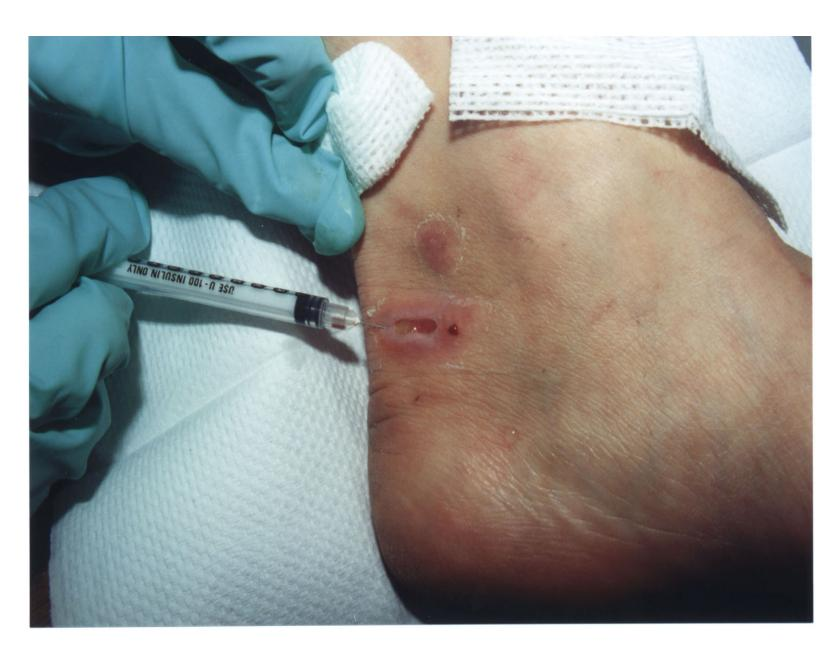



ALL SPECIALITIES V

REGISTER or LOGIN

CME COVID-19 Updates The Journal of Family Practice ▼

Diseases & Conditions ▼

Specialties ▼

For Residents ▼

Multimedia ▼

ADVERTISEMENT

ADVERTISEMENT

PHOTO ROUNDS

Back from the Peace Corps—with skin lesions from South America

J Fam Pract. 2002 July;51(7):531-536

By Jonathan J. Sorci; SD; MD; Ximena Cordova, MD; Richard P. Usatine, MD

Author and Disclosure Information















PDF DOWNLOAD 1

ADVERTISEMENT



















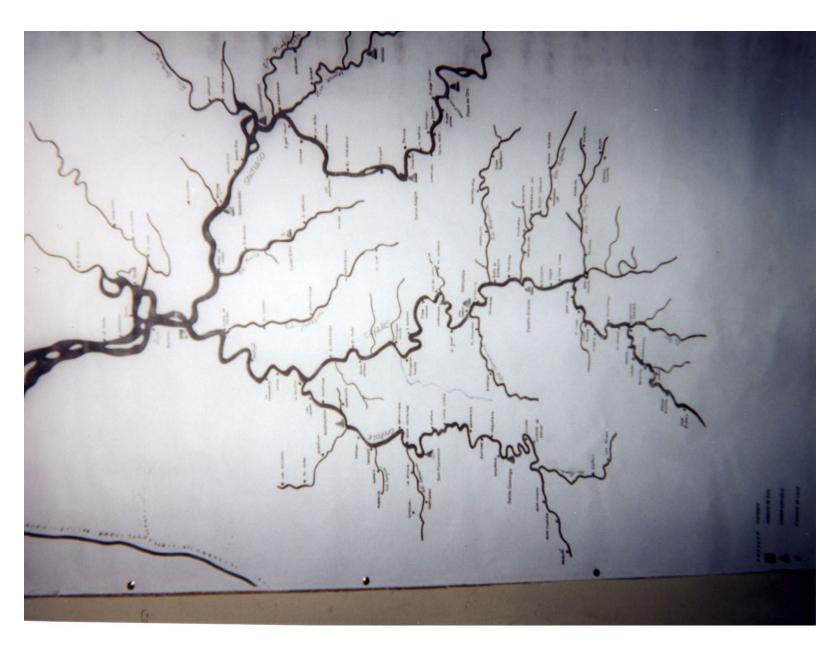







































































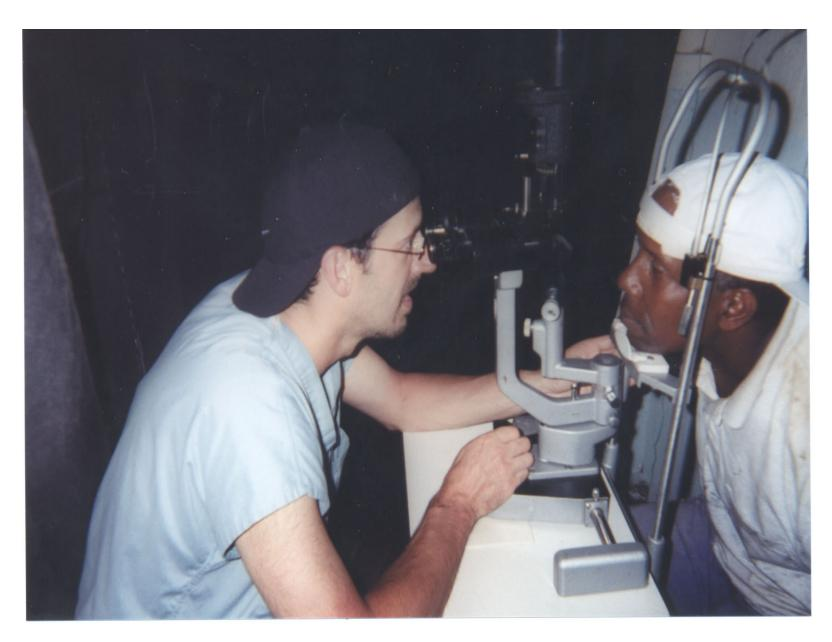



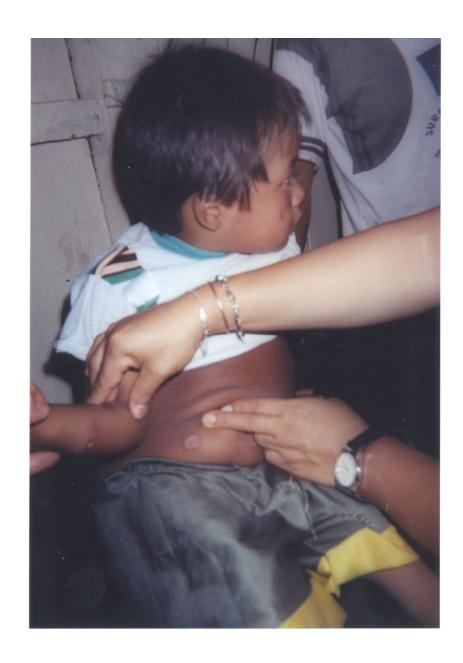























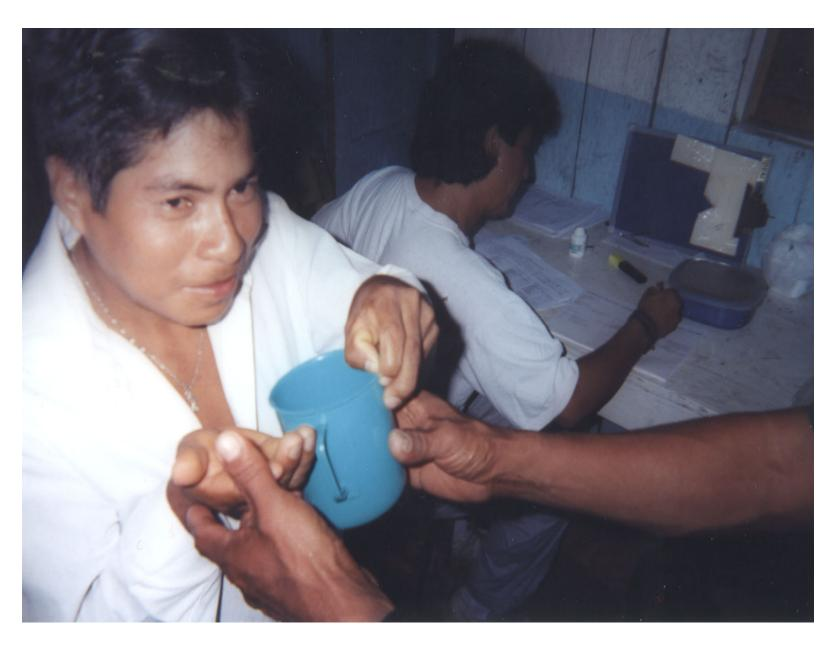



















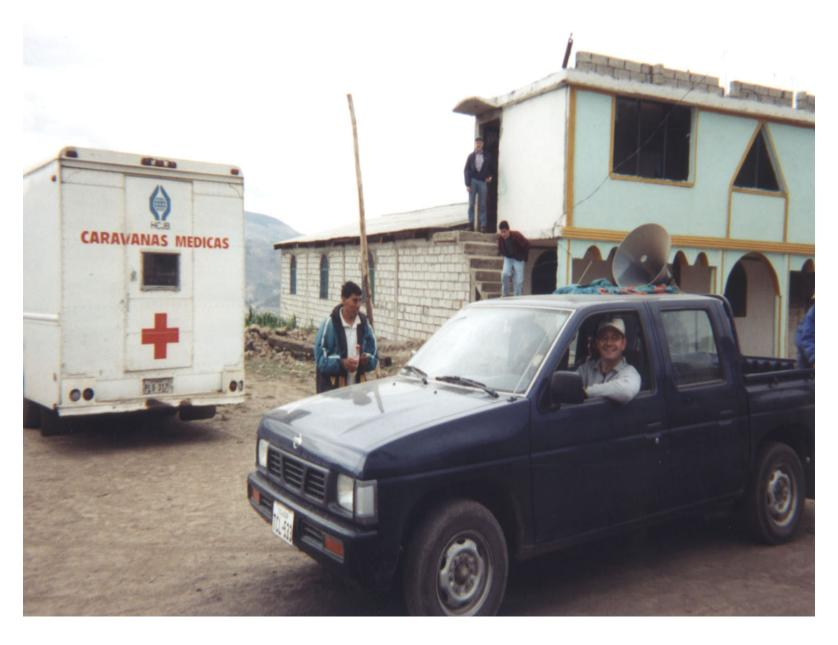











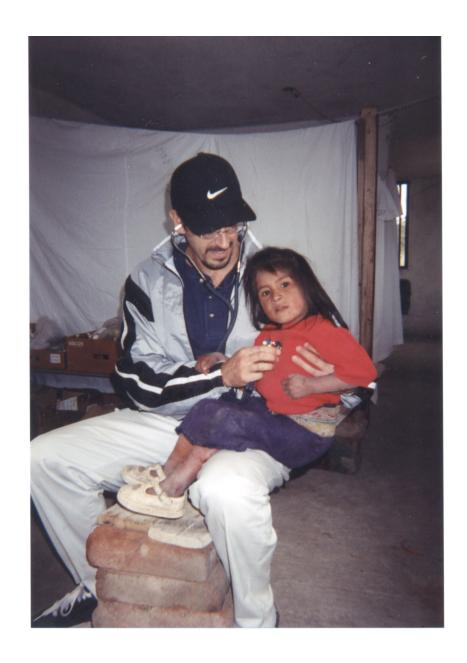



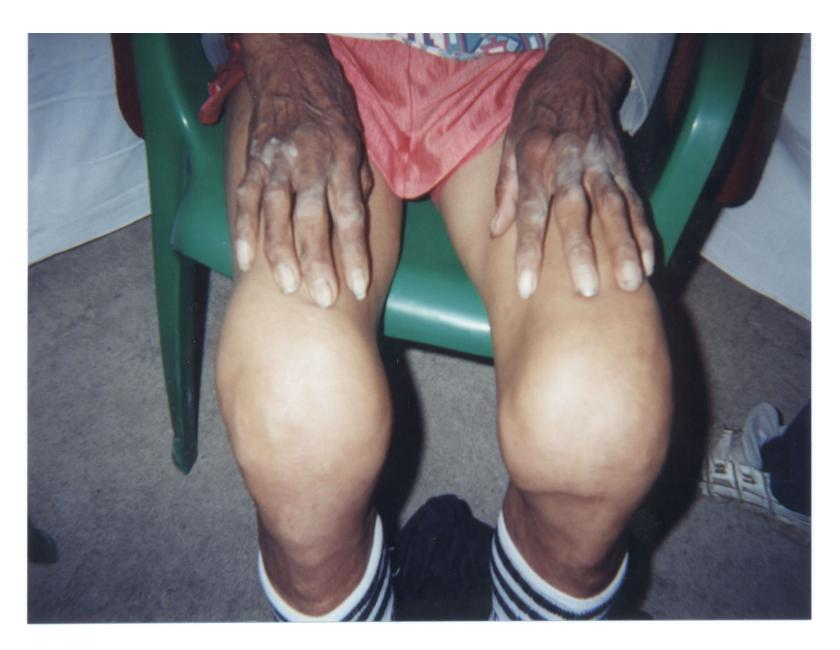



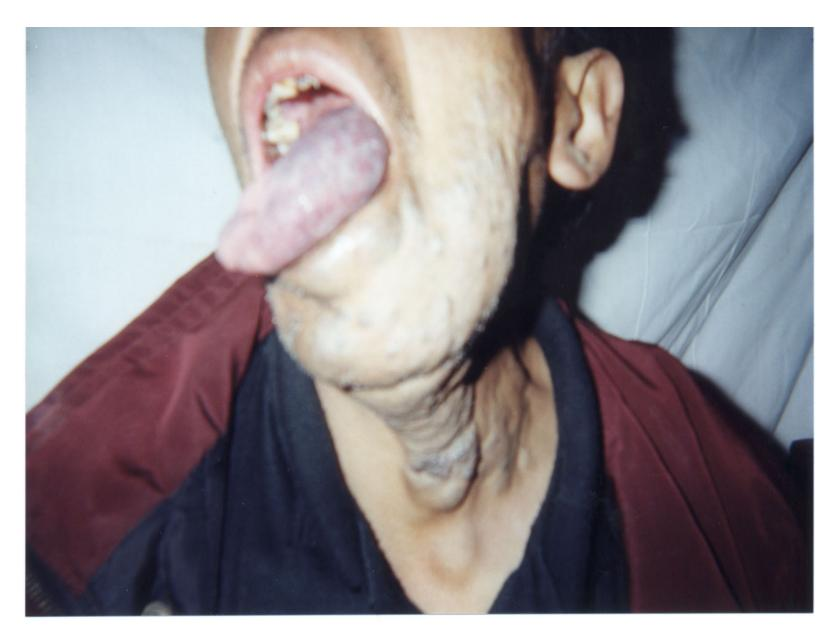







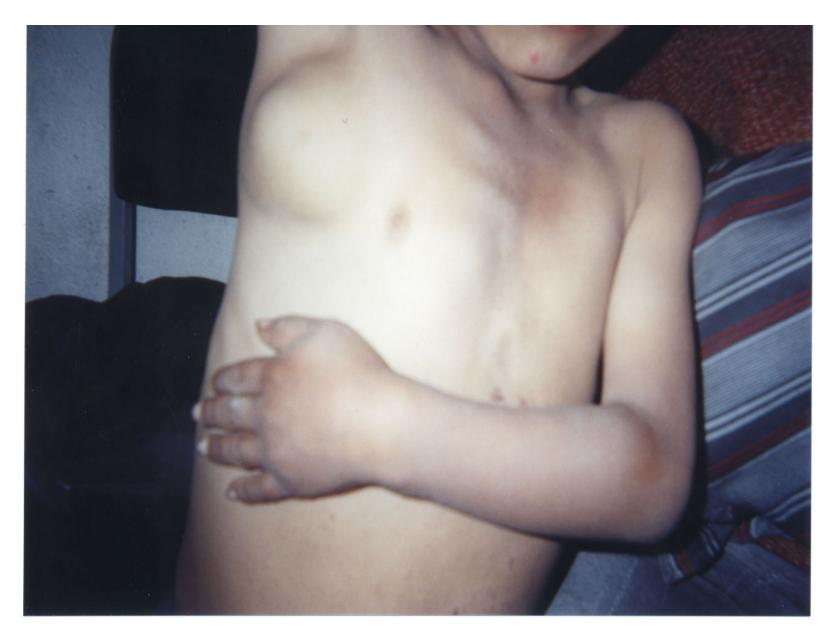



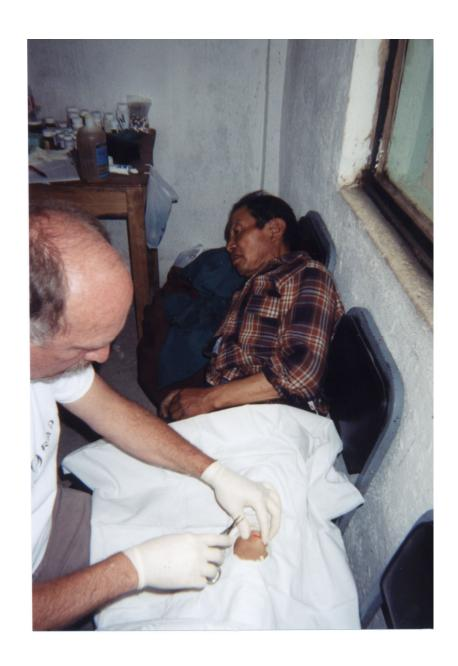



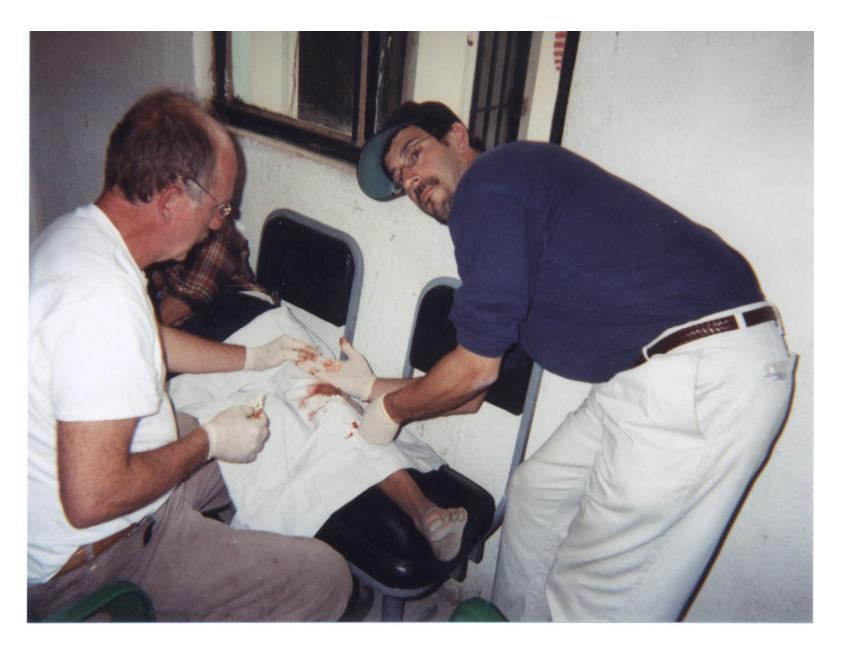











































































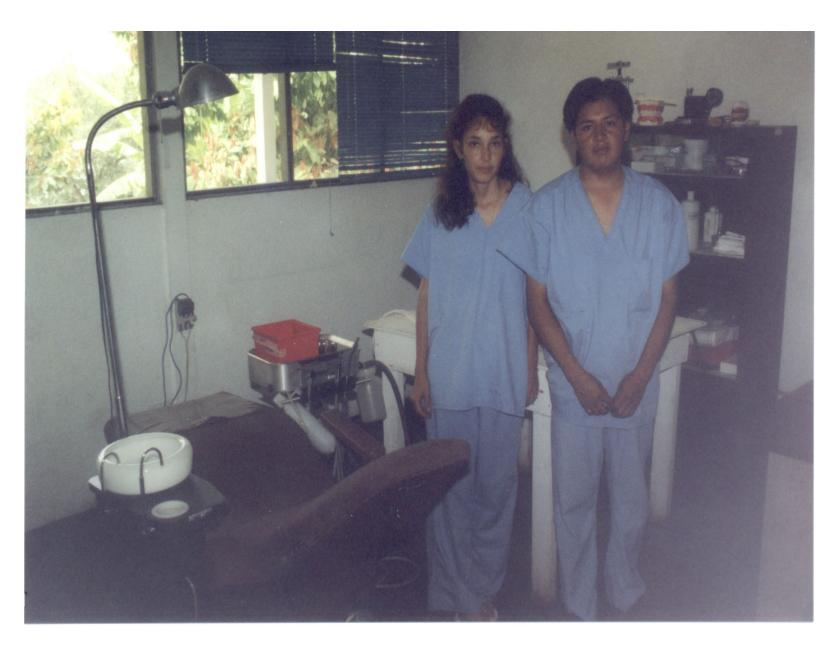



















































































































































































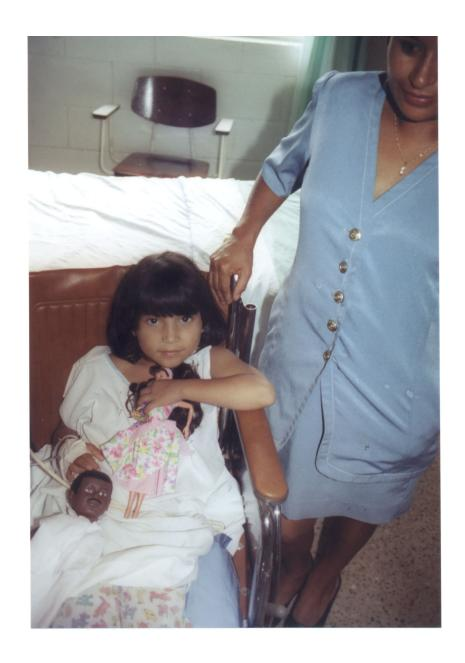



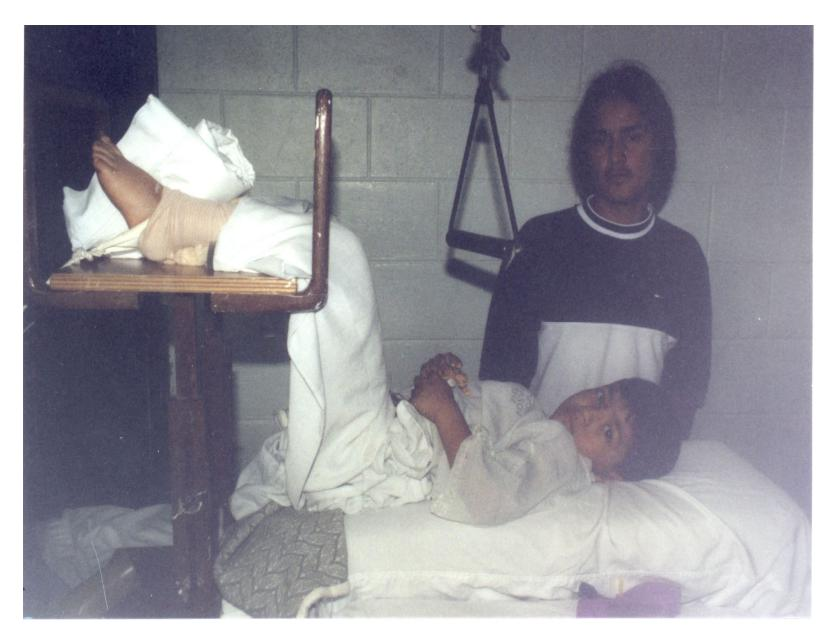



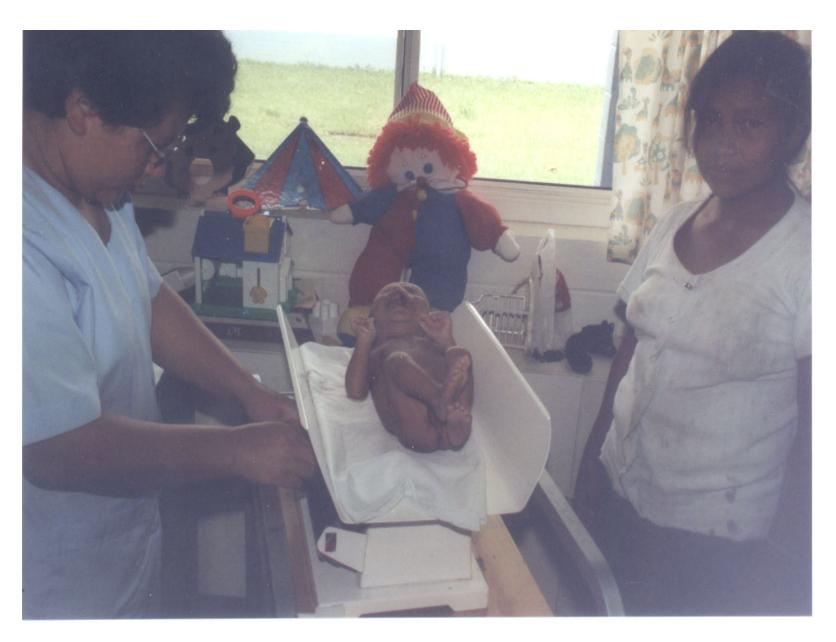







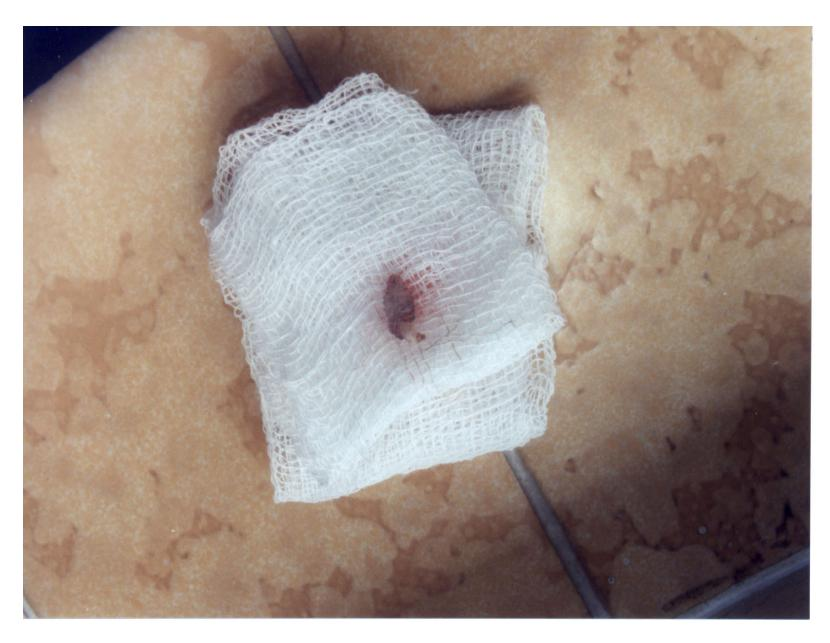



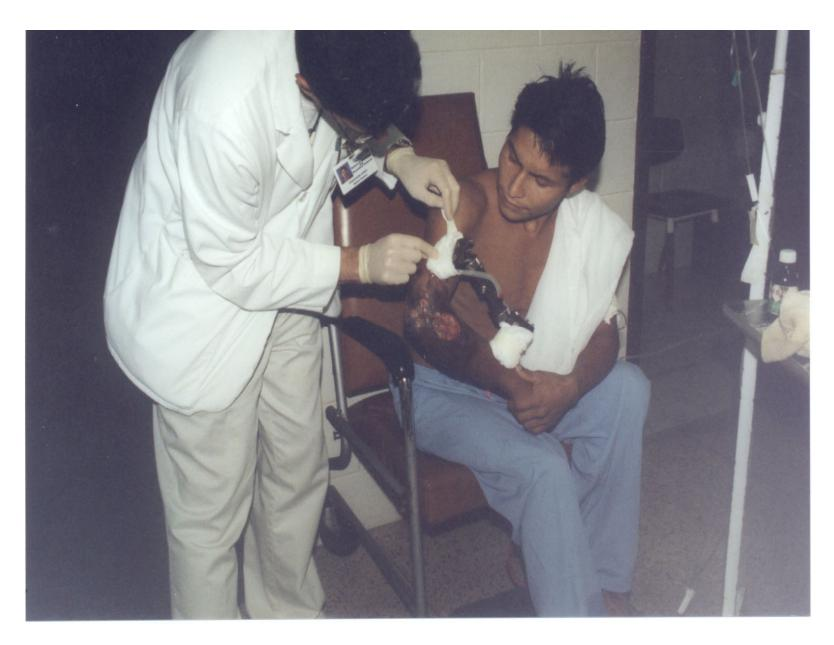



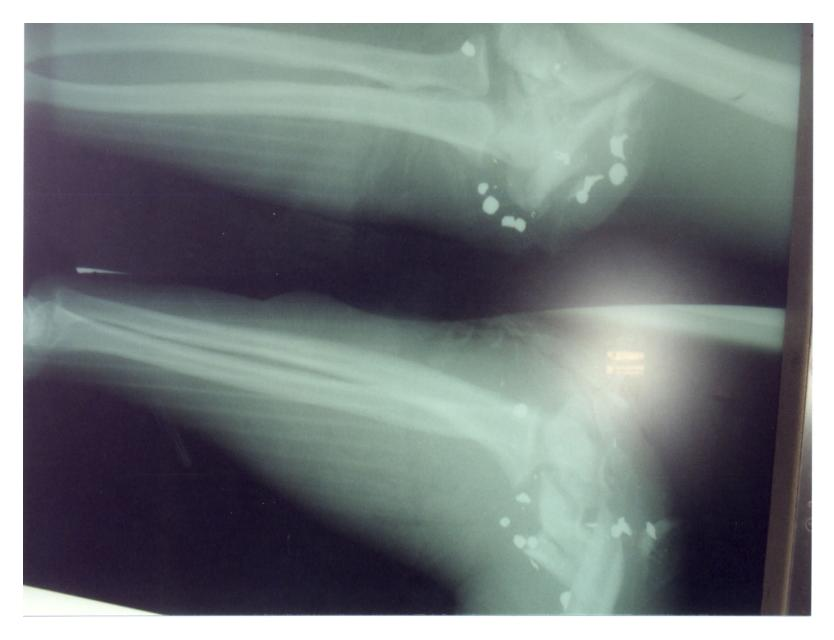



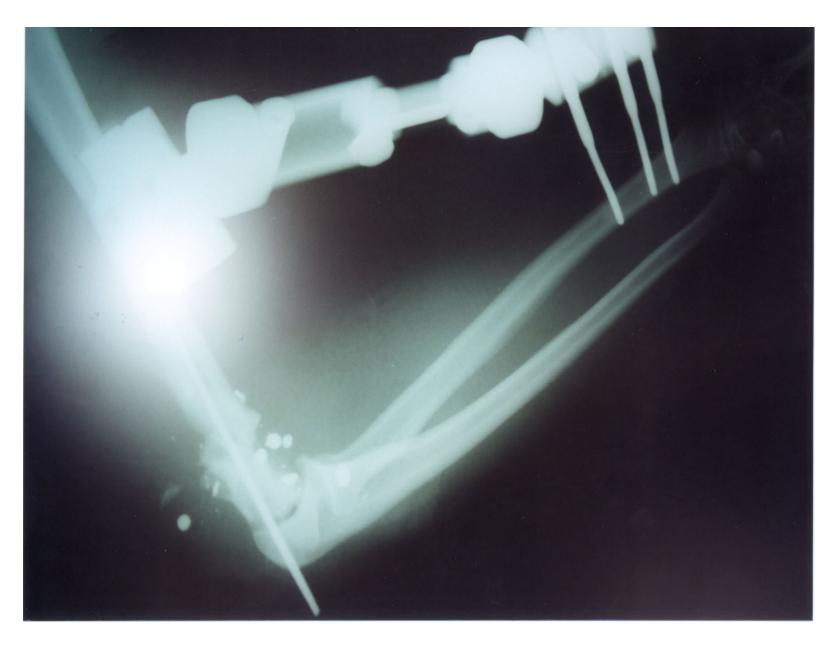



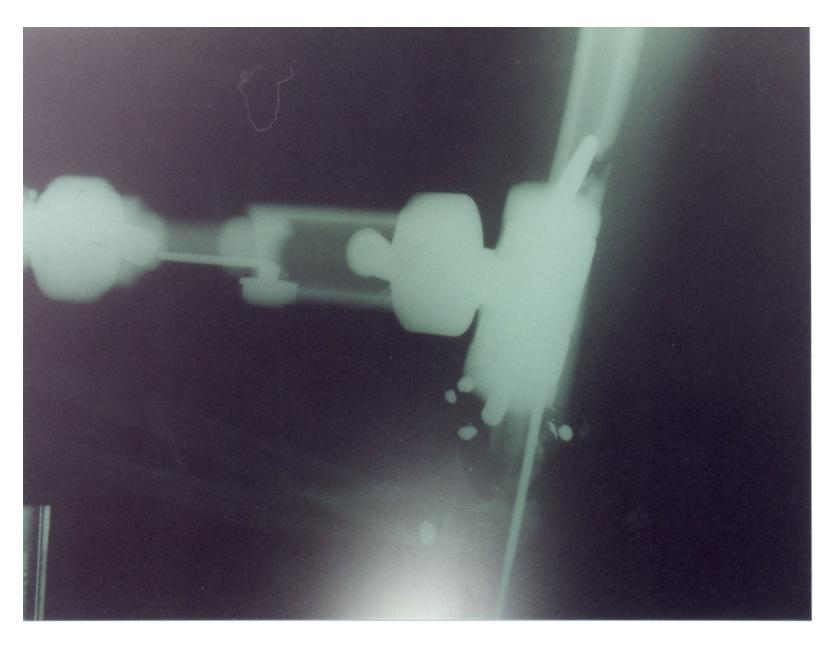



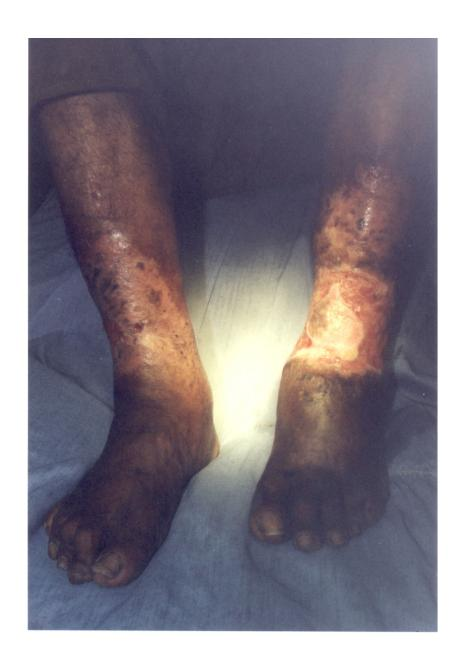



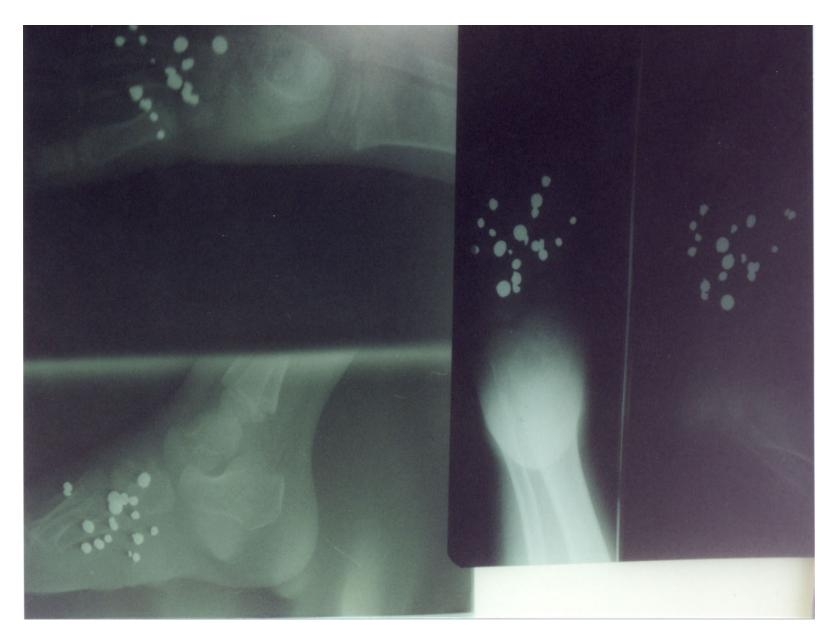



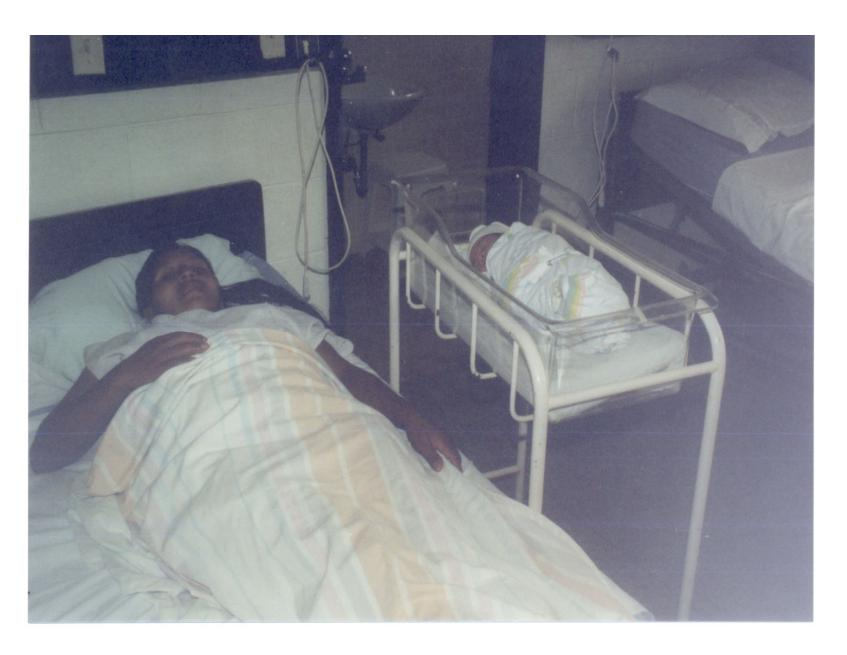



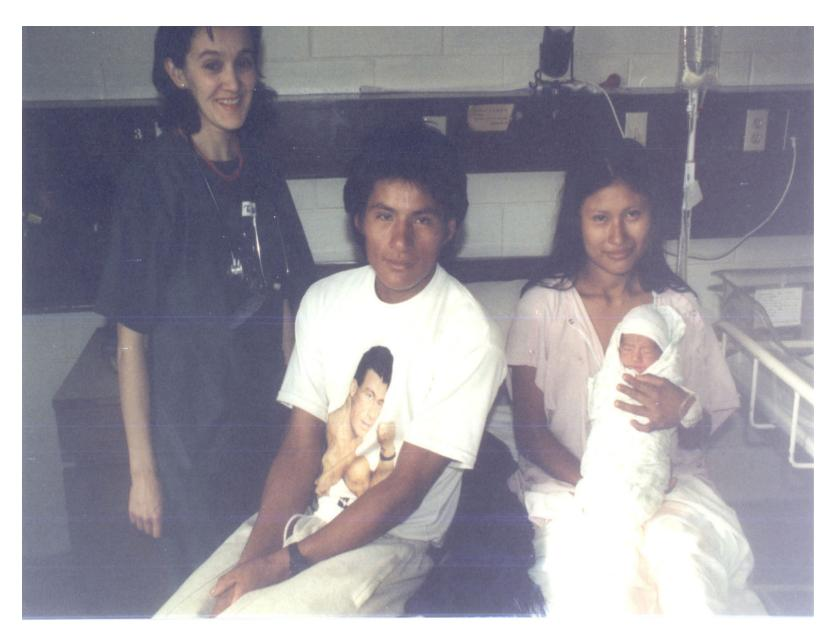



Thank You!

